Mediastinum

Subdivisions of mediastinum - versions

MEDIASTINUM: space in the thoracic cavity, above the diaphragm, between the two lungs



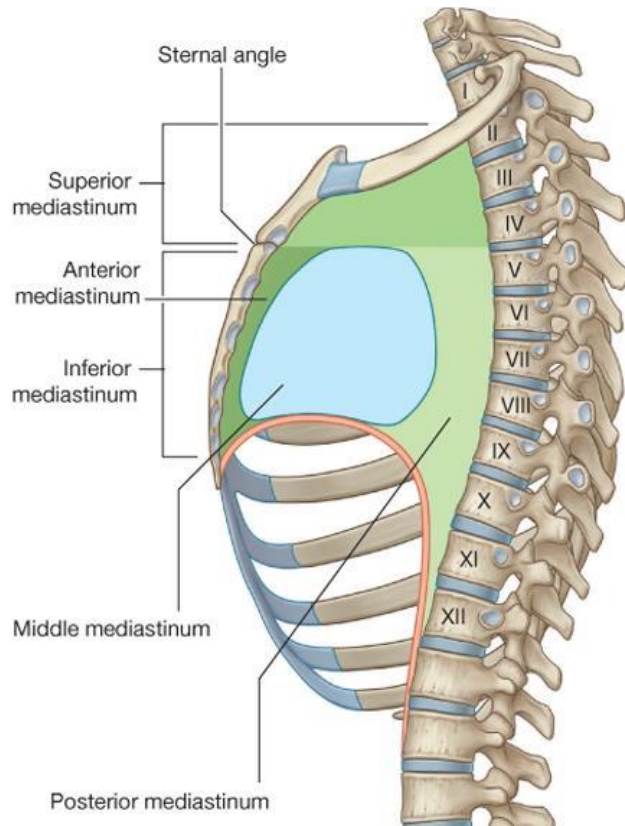

Version 1

Superior / Inferior (ant. + med. + post)



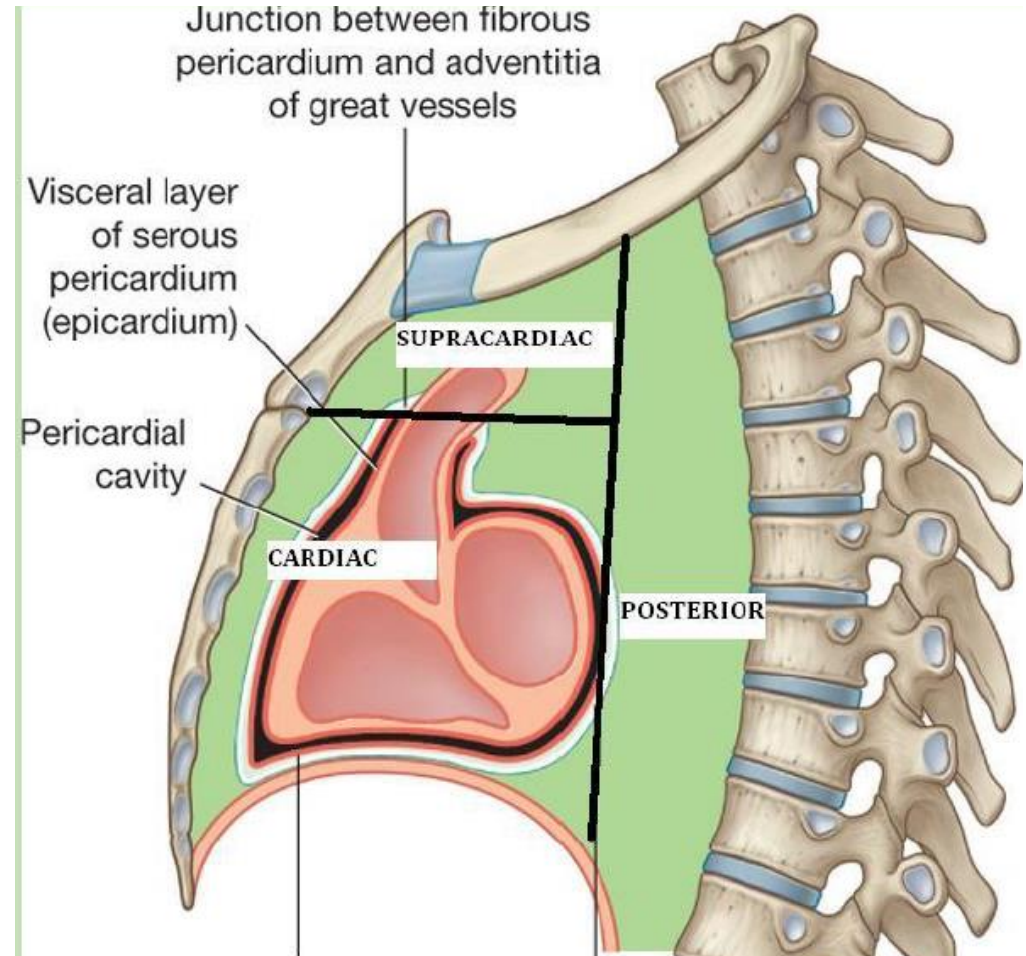

Version 2

Anterior (cardiac + supracardiac) / Posterior

Layers in the **supracardiac mediastinum**

1. Thymus
2. Large veins (SVC, Brachiocephalic, Azygos)
3. Phrenic n., pericardiophrenic a.v.
4. Aortic arch + branches, vagus n. (recurrent lar.)
5. Trachea

Structures in the **cardiac mediastinum**

pericardium (layers), heart, ascending aorta,
pulmonary trunk, superior vena cava
phrenic nerve, pericardiophrenic a.v.

Structures in the **posterior mediastinum**

Esophagus

Thoracic aorta and branches (esophageal, tracheal,
bronchial, pericardial, sup.phrenic a., post.intercostal a.)

Azygos - hemiazygos, acc. hemiazygos veins

Thoracic duct

Nerves: vagus n., intercostal nerves, sympathetic
trunk, greater and lesser splanchnic nerves)

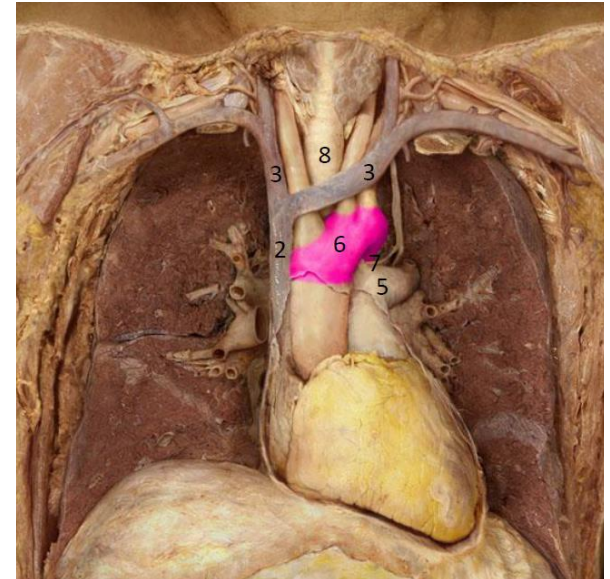

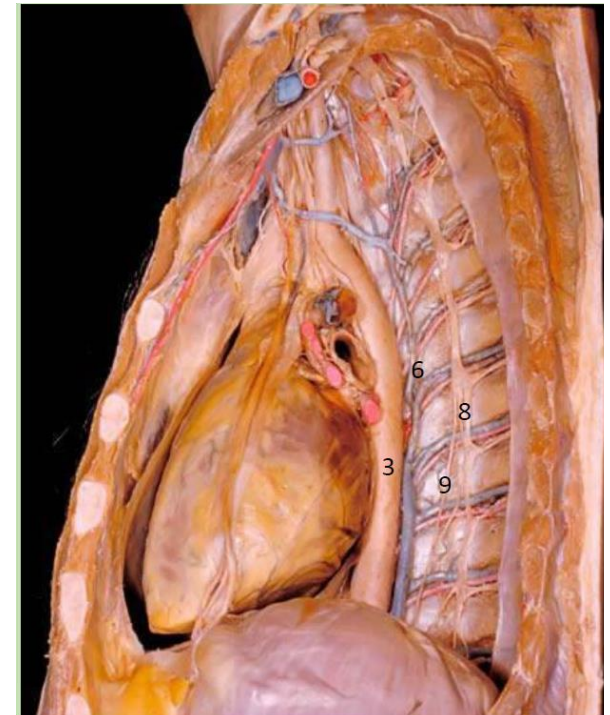

Circulatory system position of the heart

The circulatory system



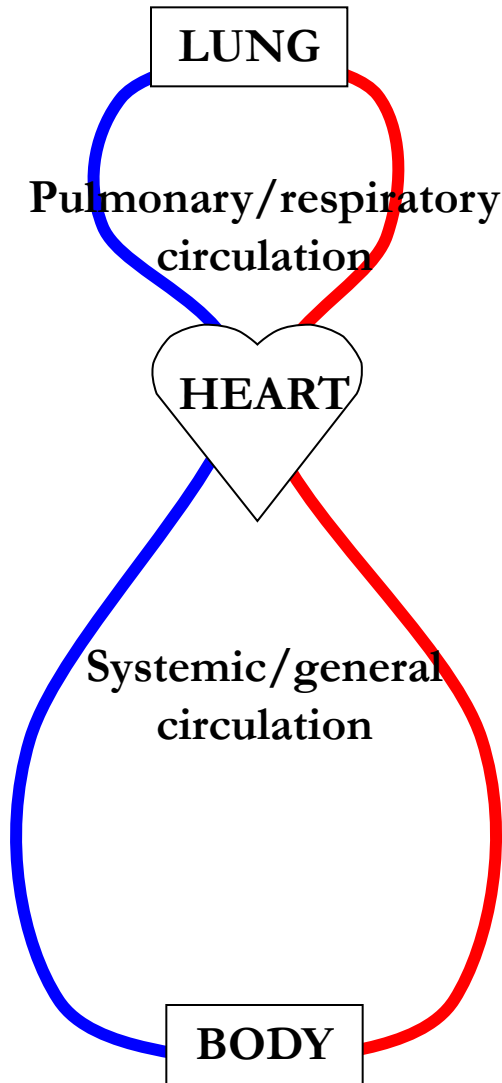

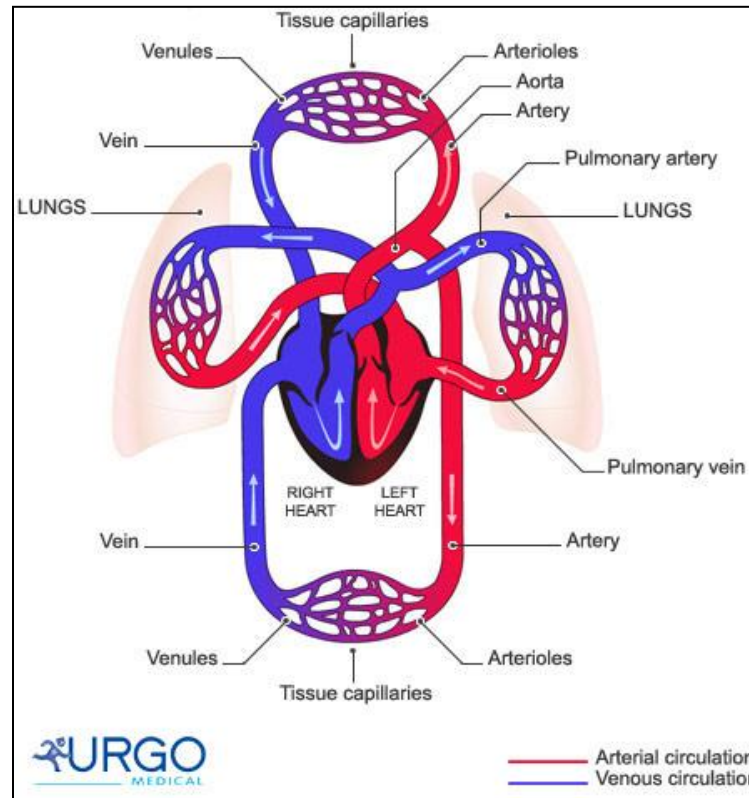

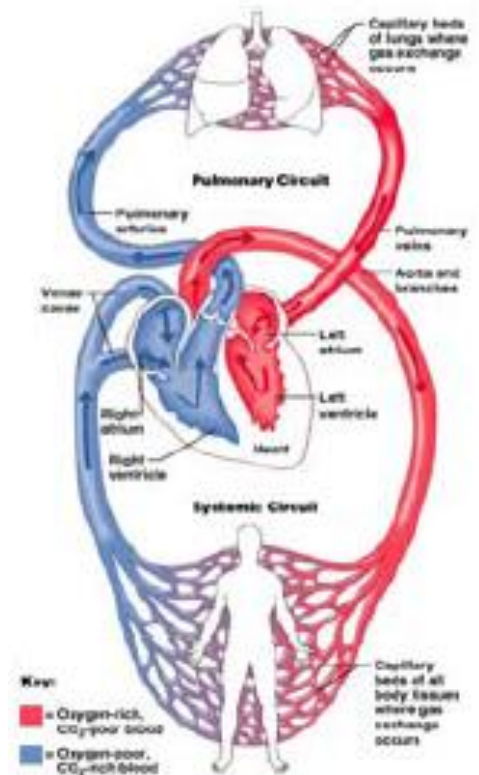

Position of heart

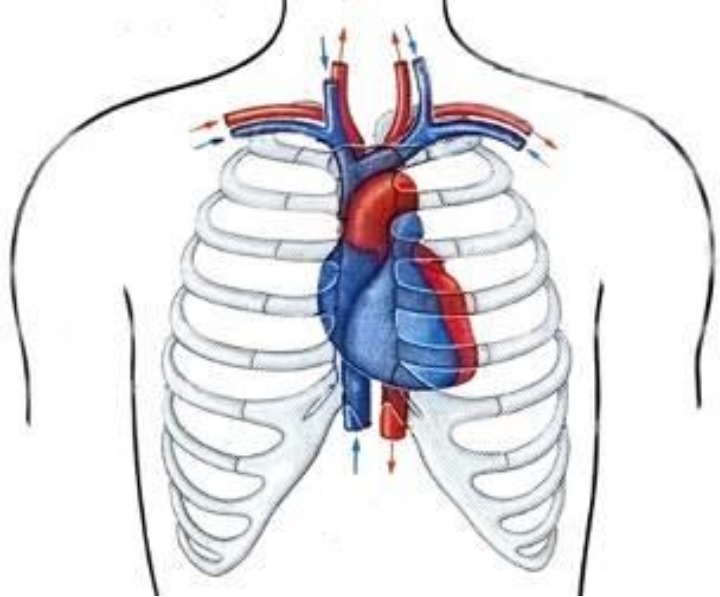

Position of heart



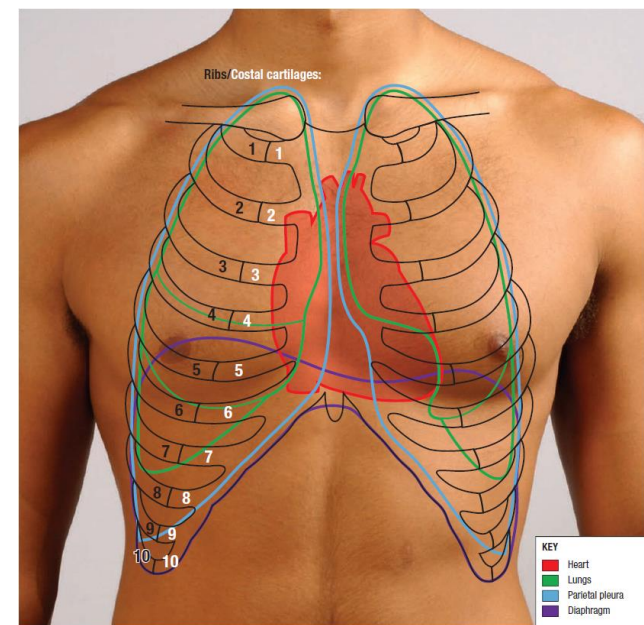

Thoracic cavity

- mediastinum cardiacum
- above diaphragm
- between mediastinal pleuras

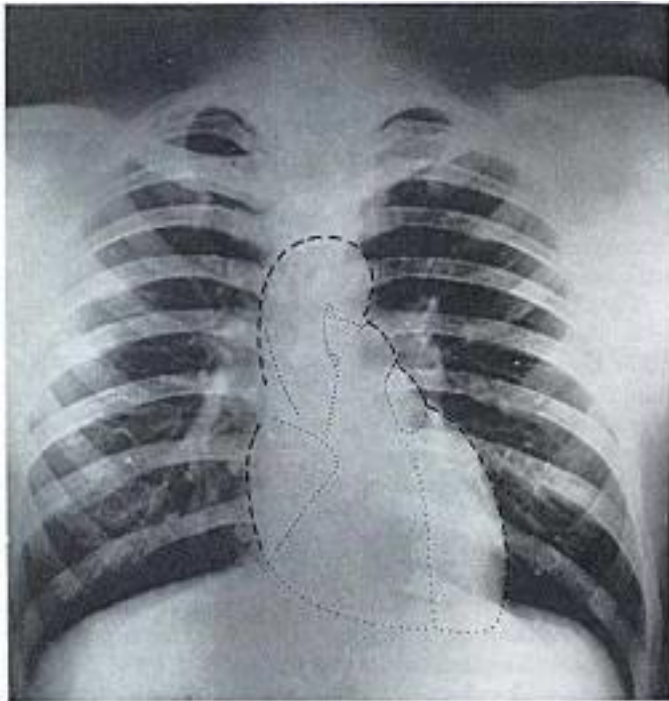

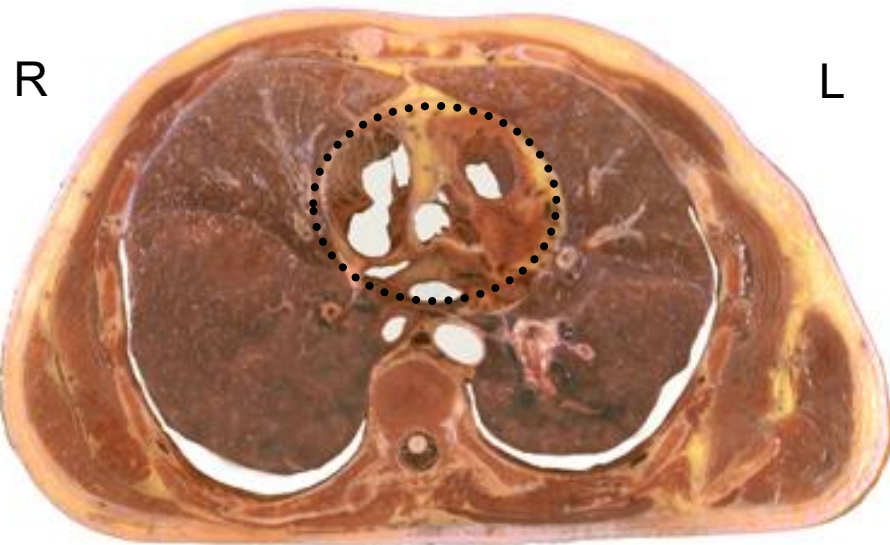

Surfaces of the heart

Surfaces of heart



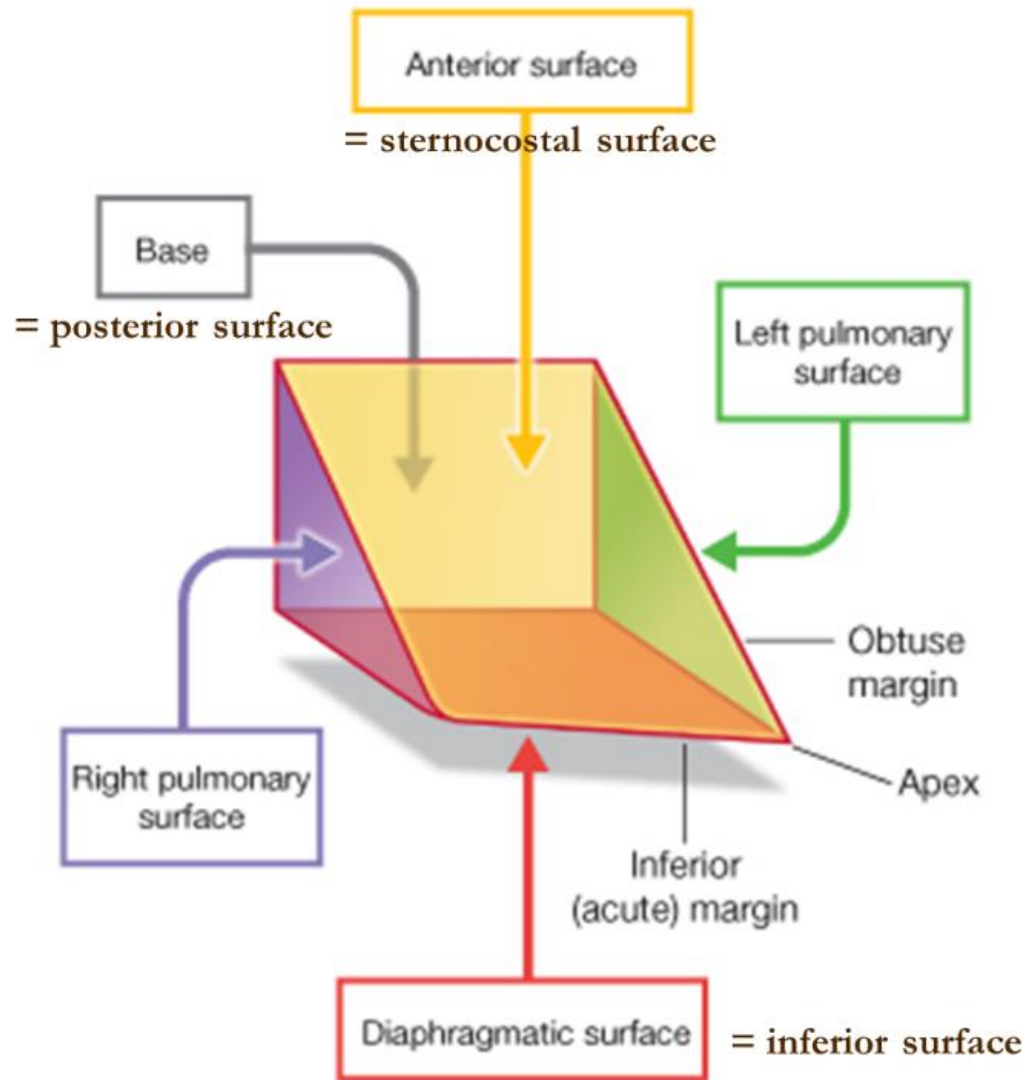

Heart: sternocostal surface (facies sternocostalis)



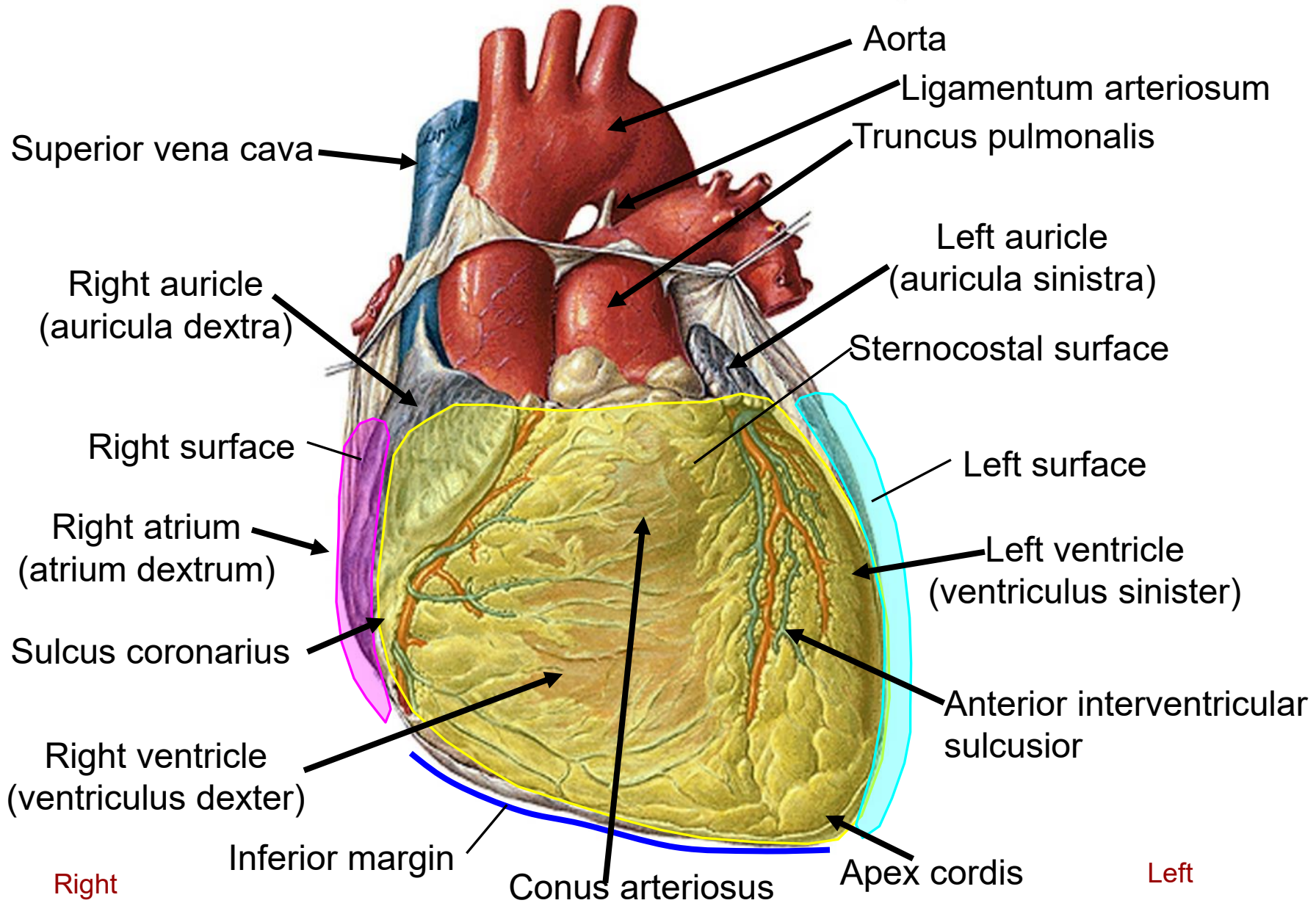

Heart: inferior and posterior surface

